

RADIOLOGY REPORT

PATIENT NAME: AAAAAAAAAAAAAA YYYYYYYYYYYYYYYYYY
DATE OF BIRTH: 03/12/44
DATE OF EXAMINATION: June 14, 2044
REFERRING DOCTOR: Dr. DDDDDDDDDDD KKKKKKKKKK

TYPE OF EXAMINATION: Computed tomography utilizing volumetric data acquisition in order to minimize radiation dose to the patient.

DIAGNOSTIC IMPRESSION

The imaged region of the spine demonstrates minor physiologic calcifications of the ligaments associated with C1/C2. Multiple teeth are missing. Mild mucosal thickening of the left maxillary sinus is noted. The remainder of the scan is essentially unremarkable for evidence of trauma, cyst involvement, fibro-osseous lesions or tumor formation within the imaged volume of anatomy. Study should be correlated with clinical examination, medical history and patient dialogue.

DETAILED ANALYSIS: The three-dimensionally rendered images demonstrate the relative osseous relationship of the mandible to the maxilla and the maxilla to the craniofacial base. No remarkable osseous dysmorphism is noted. The visualized portions of the upper airway appear relatively unobstructed. The panoramic image depicts a partial overview of the anatomic structures within the oral and maxillofacial complex:



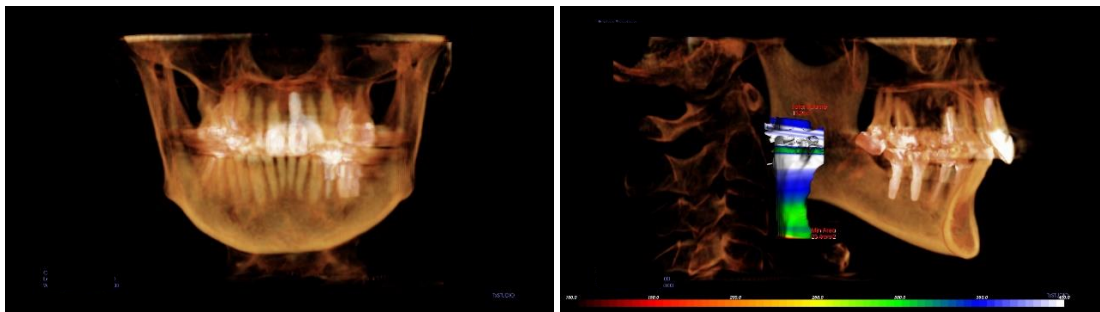

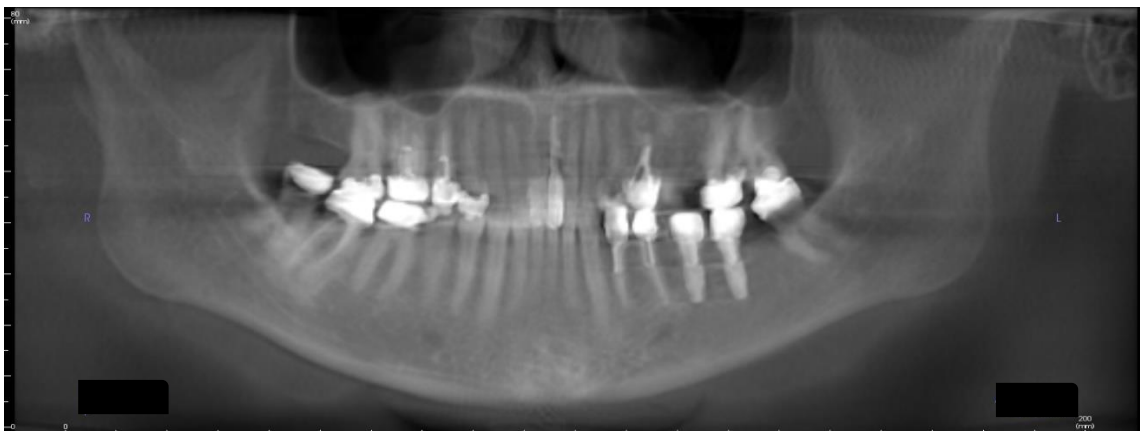

The multiplanar images depict an undistorted view of the osseous anatomy. Mild mucosal thickening of the left maxillary sinus is noted. The remaining visualized portions of the paranasal sinuses appear relatively clear bilaterally. There is no evidence of chronic or destructive sinonasal disease. The imaged region of the spine demonstrates minor physiologic calcifications of the ligaments associated with C1/C2.



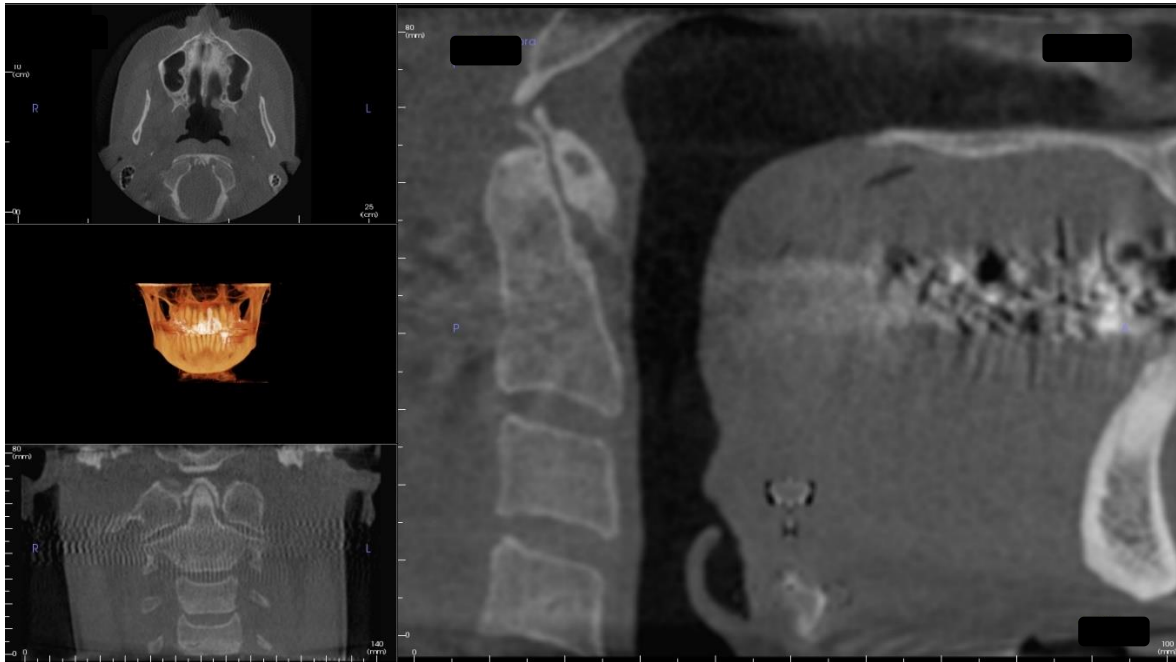

Please contact me directly at (312) 933-6666 or contact@MonahanRadiology.com if you have any questions. Thank you for referring to my practice.

A handwritten signature in black ink, appearing to read 'R Monahan', is positioned above the printed name.

Richard Monahan, DDS, MS, JD
Diplomate, American Board of Oral & Maxillofacial Radiology

June 30, 20148
Date of Report